



J.GIRON . P.FAJADET

H, 57 ans

Exposition à l' Amiante (cheminot)

Contrôle TDM systématique/retraite

...pas de signe clinique

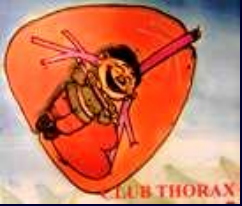

Procub, SPC, coupes fines, MPR plan trachéo-bronchique

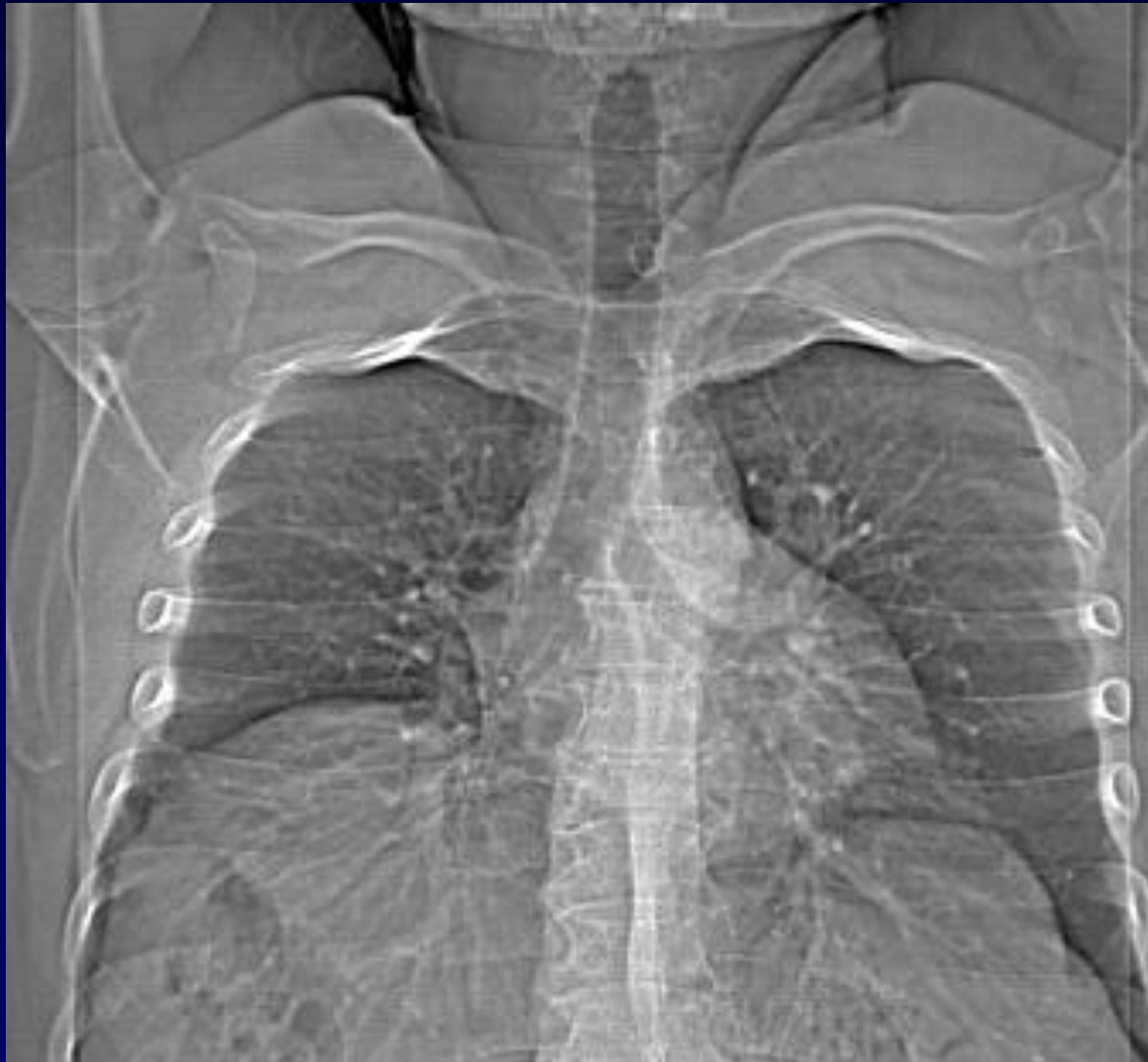

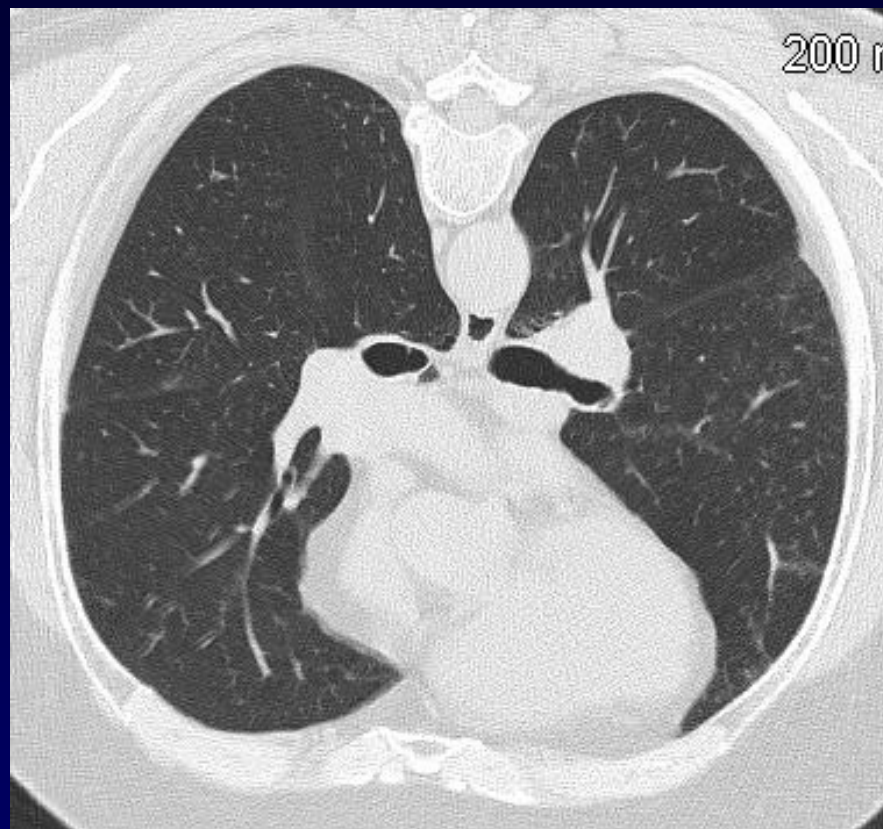

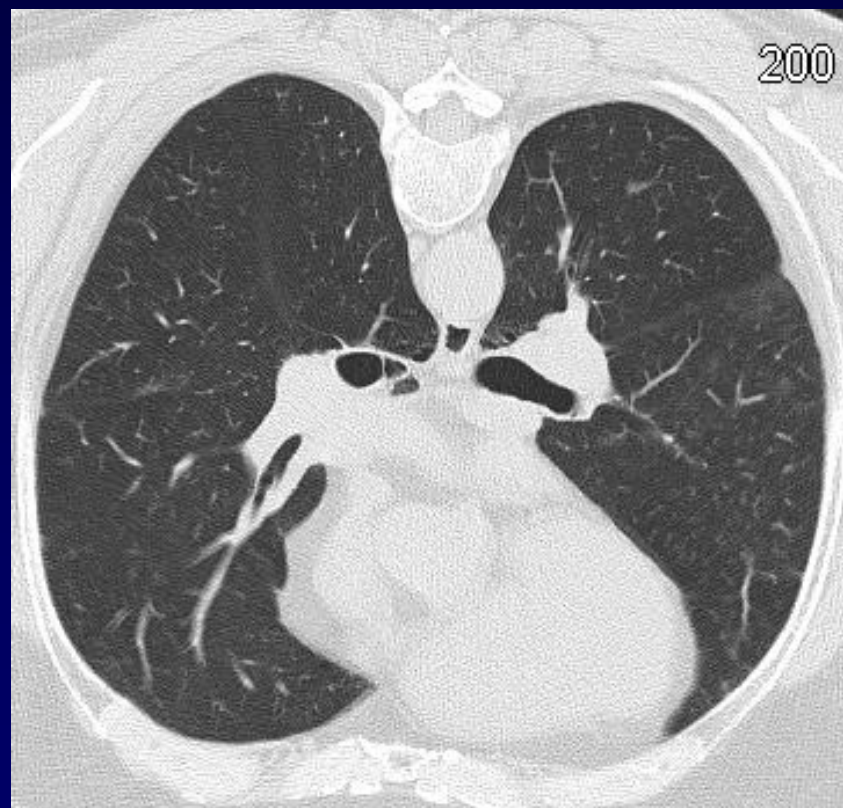

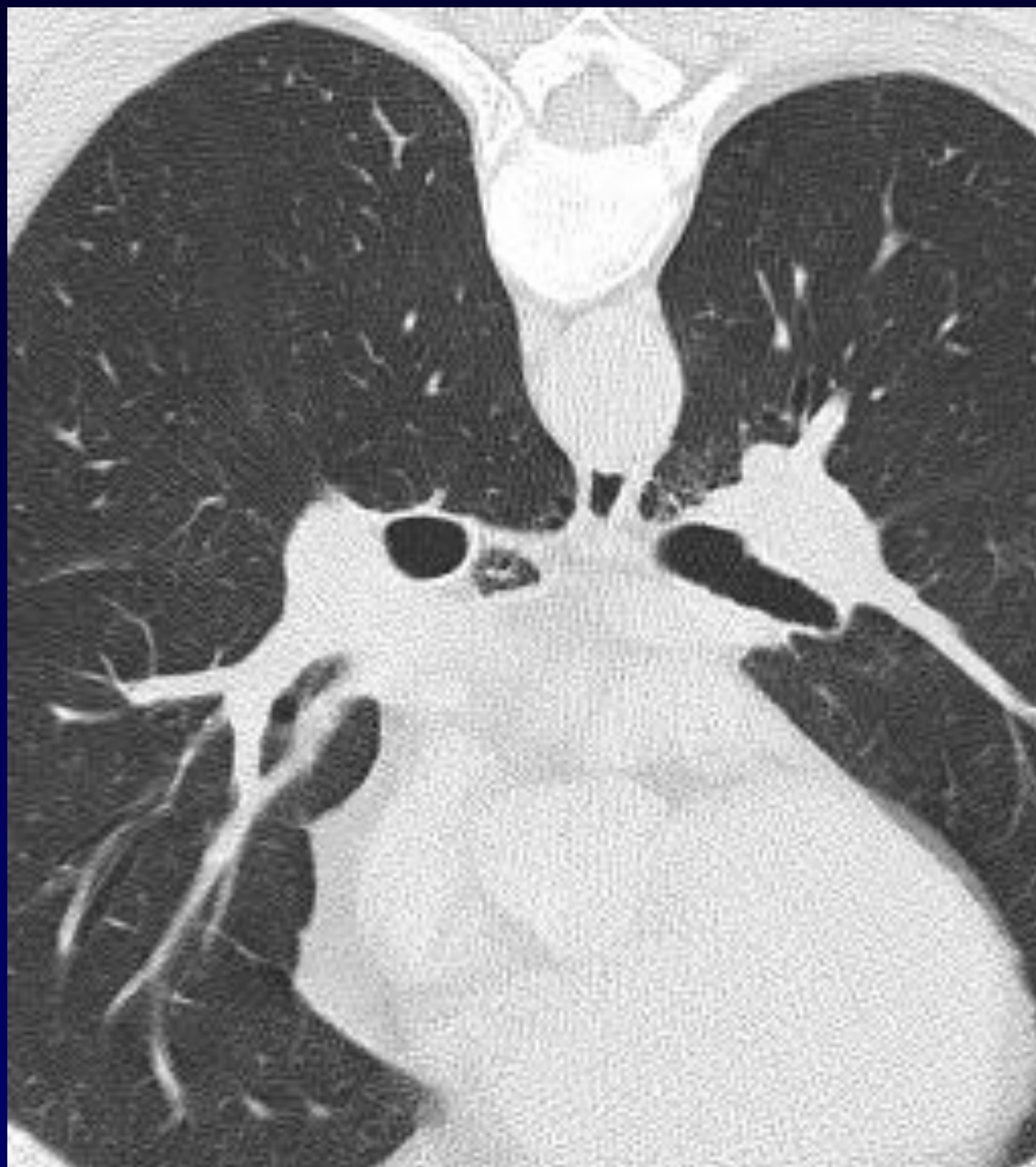

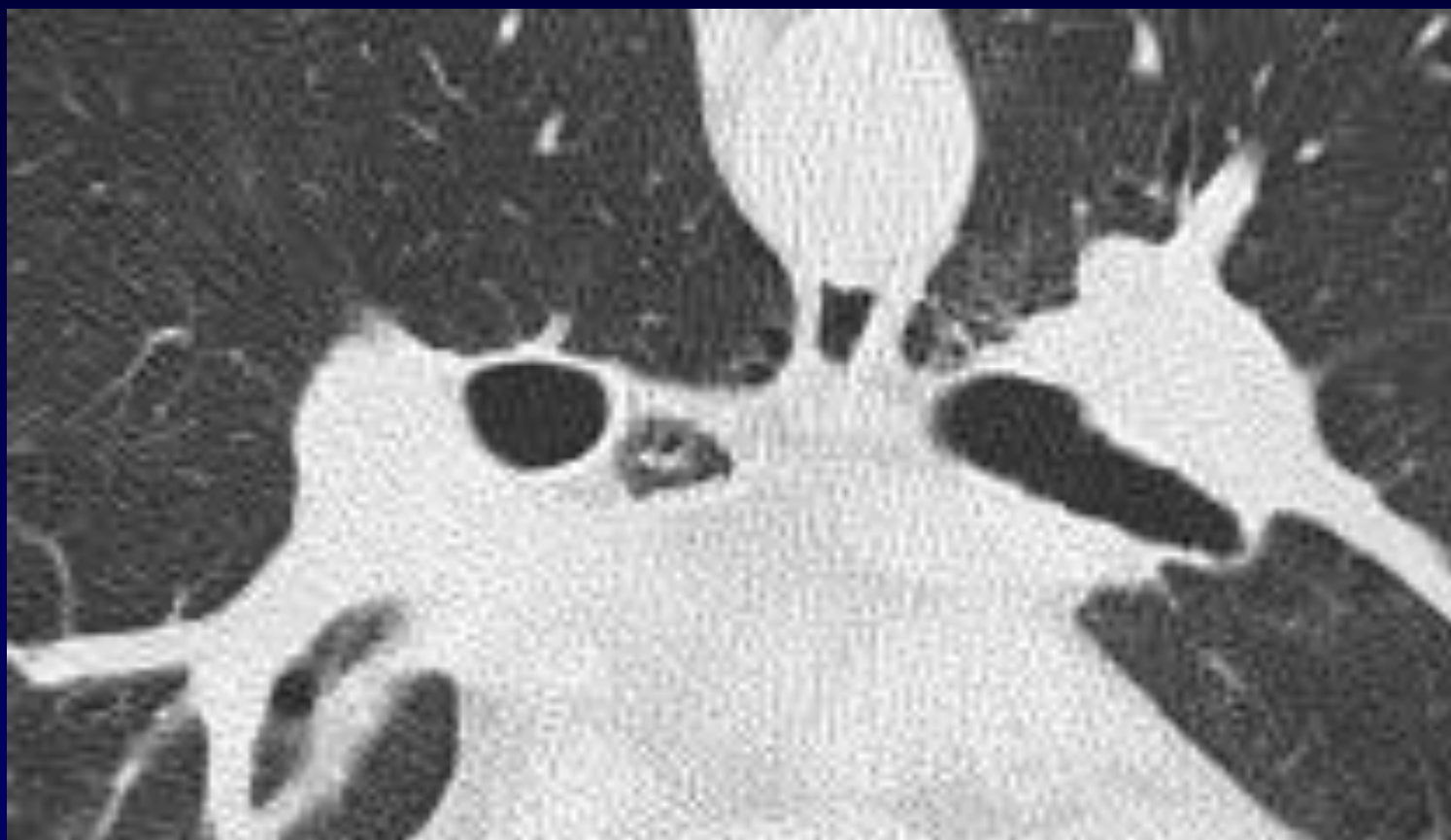

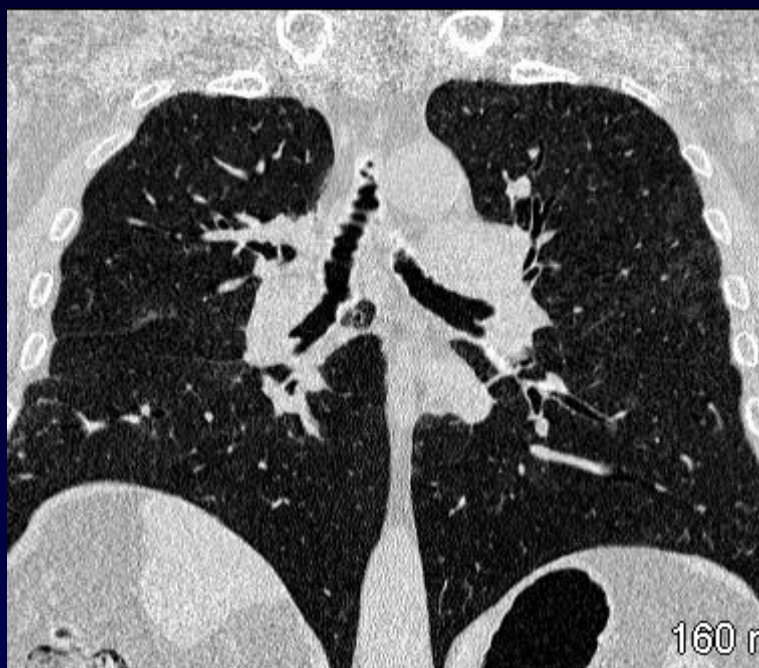

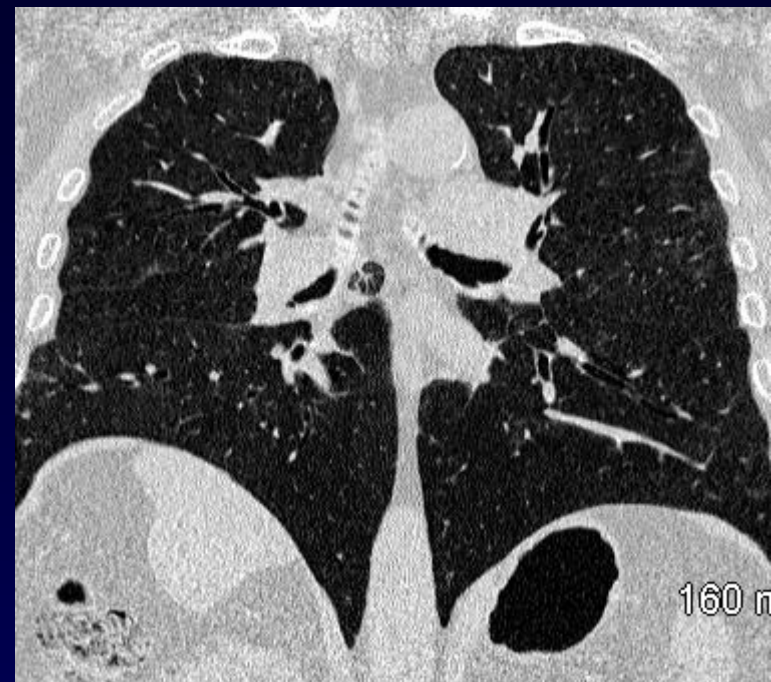

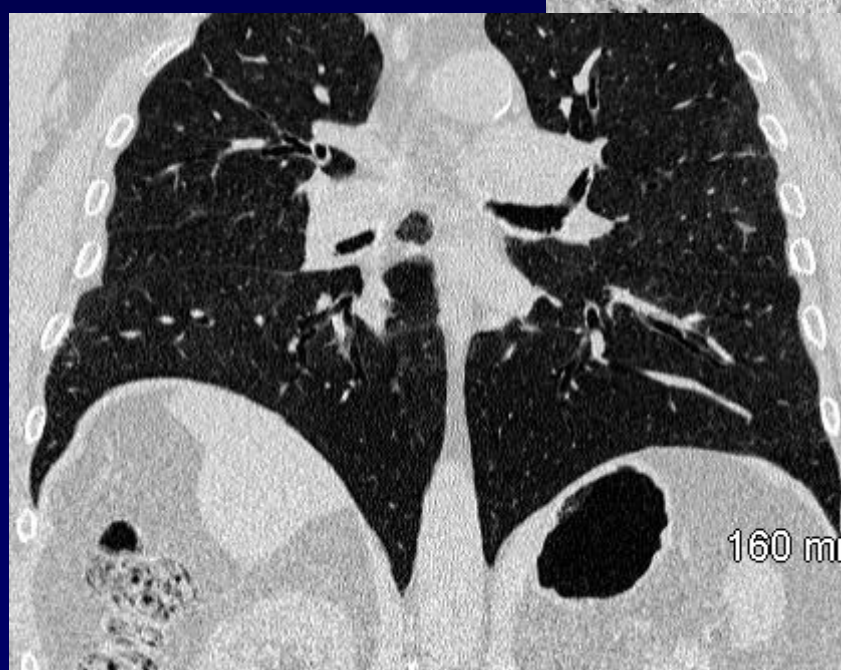



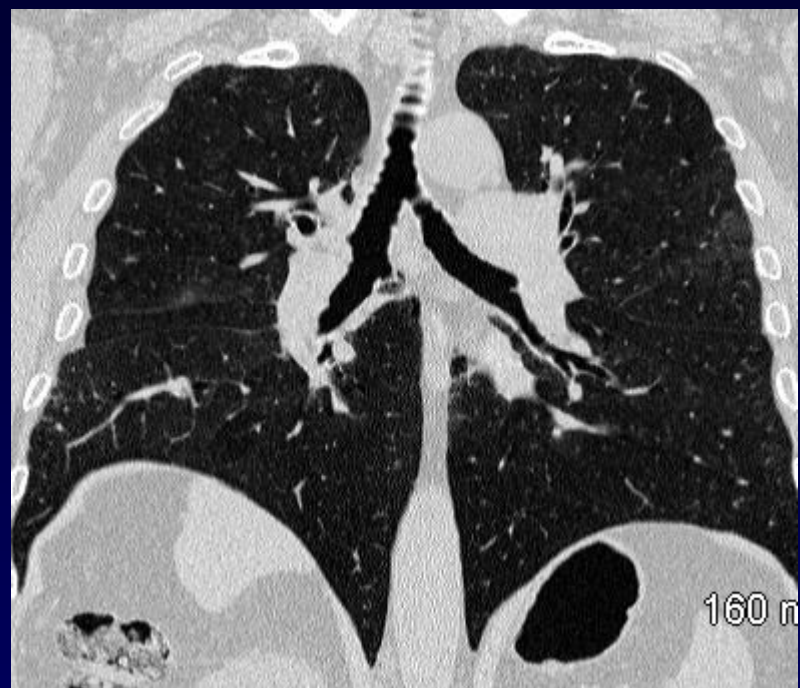

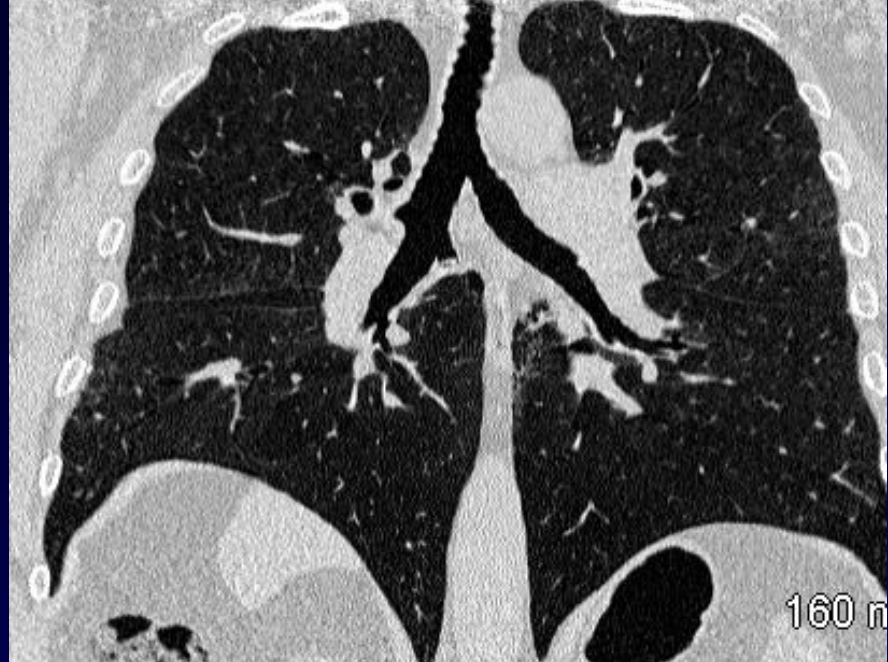

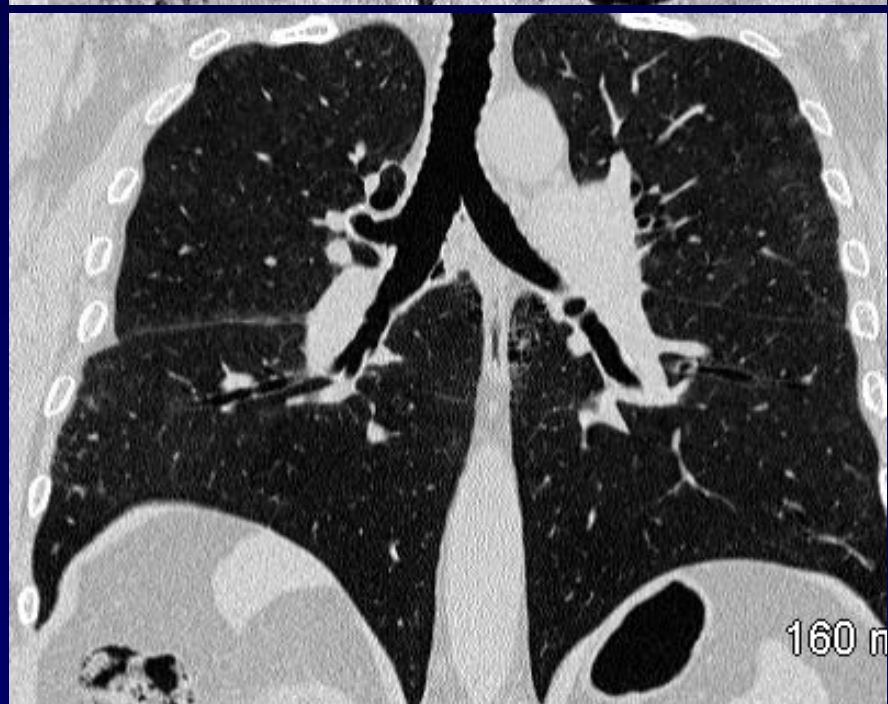



MPR sagit





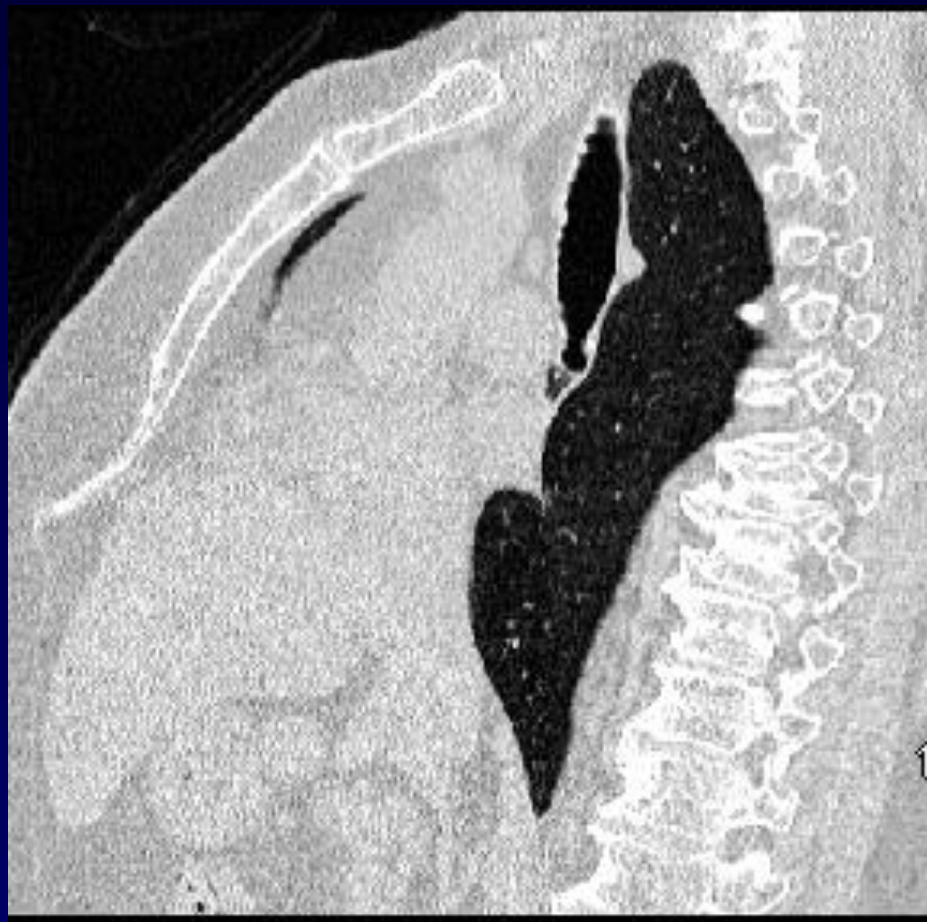

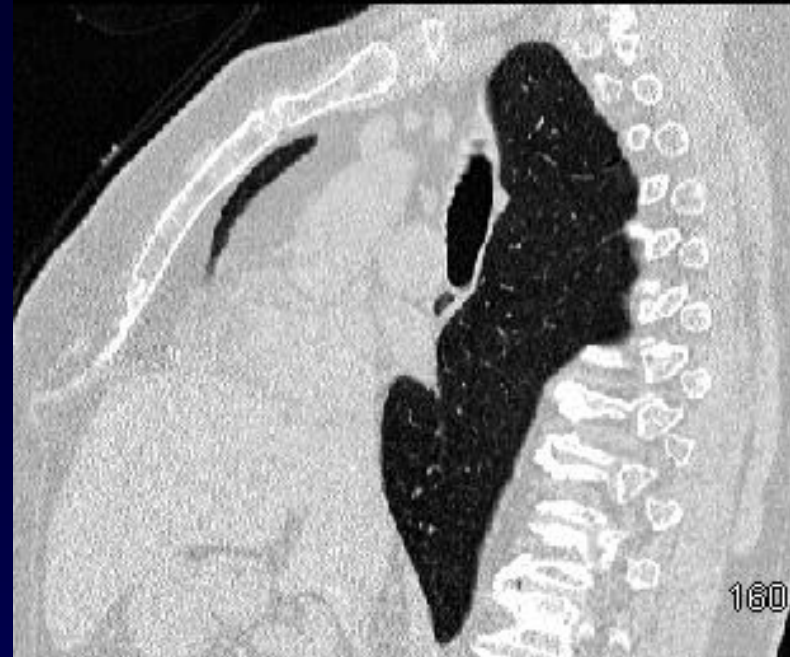

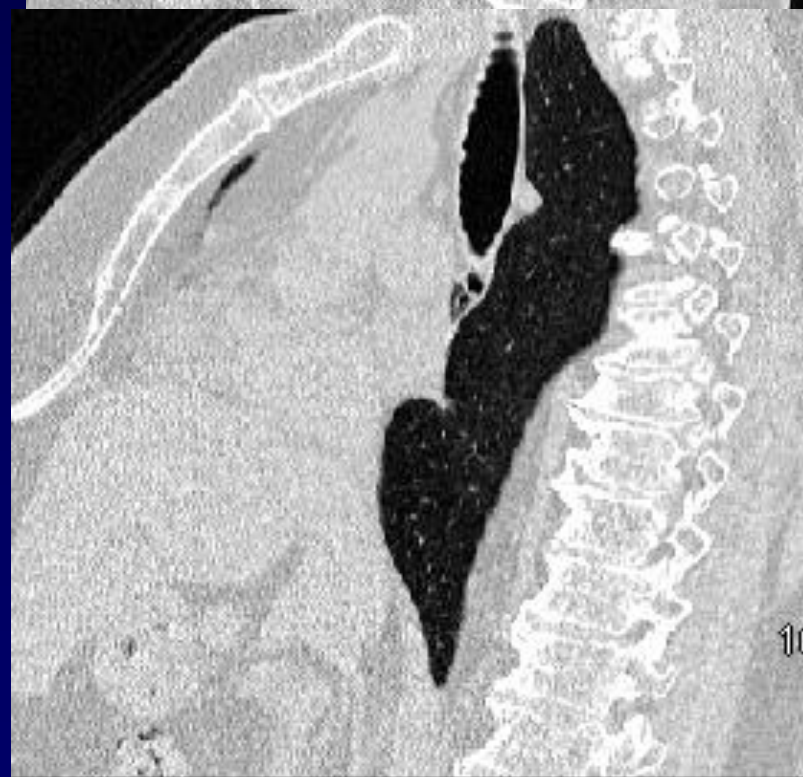

Diagnostic ?



Diagnostic

**Bronche surnuméraire droite : ?
médiale / tronc intermédiaire
non borgne / micro segment aéré**



Suivi:

FortuitSignalé ...sans plus



